Optimal Therapy for Achalasia and EGJOO in 2021

Abraham Khan, MD Associate Professor of Medicine Medical Director, Center for Esophageal Health NYU Langone Health





Multidisciplinary Collaboration. Personalized Treatment Strategies Patient Advocacy

Disclosures

• Consultant: Medtronic





Objectives

- To review:
 - The importance of an accurate diagnosis of achalasia or EGJ outflow obstruction (EGJOO) before considering treatment options
 - The evidence that guides optimal therapy for achalasia and EGJOO





Chicago Classification version 4.0 (CCv4.0): Hierarchical Classification Scheme

- Manometry remains standard tool to subtype achalasia based on pattern
 - Assumptions
 - Other diagnostic testing supports diagnosis
 - Pseudoachalasia excluded
- Conclusive achalasia on esophageal highresolution manometry (HRM)
 - Abnormal median IRP in at least primary position
 - Type I: 100% failed peristalsis without PEP
 - Type II: 100% failed peristals is with PEP $\geq 20\%$ of swallows
 - Type III: ≥20% premature swallows and no peristalsis

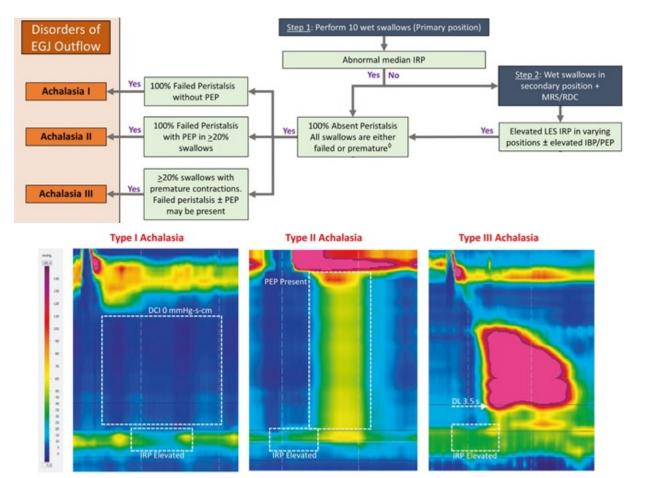





Khan A et al. Neurogastroenterol Motil 2021 Yadlapati R et al. Neurogastroenterol Motil 2021

EGJOO: Prior HRM Classifications

- Based on some peristalsis with elevated integrated relaxation pressure (IRP) suggesting potential poorly relaxing EGJ
- Natural history based on HRM diagnosis
 - 2015 study of 34 patients with idiopathic EGJOO with 82% requiring no treatment and only 3 patients developing achalasia within 2 years
 - 2017 study of 30 patients with EGJOO followed for a mean of 2.8 years with only 7 patients getting treatment (medical or procedural) and majority were asymptomatic
 - 2018 study of 112 patients with EGJOO and only 7 deemed to have a clinically significant idiopathic EGJOO
- Supine IRP = 21.1 mmHg Upright IRP = 11.2 mmHg

- A manometry pattern
 - It is not necessarily clinically relevant
 - Primary EGJOO based on HRM may not be related to inadequate LES smooth muscle relaxation
 - However: definitive achalasia treatment sometimes offered in carefully selected patients
 - Example: 2021 retrospective multicenter study of 55 POEMs for 'symptomatic' EGJOO
 - 94% success of Eckardt score ≤3 at mean 117 days; 66% GERD by pH study (18 patients)
 - Lack of long-term follow-up



Liquid Barium &

12.5mm Barium

Tablet Pass

Van Hoeij FB et al. Neurogastroenterol Motil 2015 Song BG et al. Neurogastroenterol Motil 2018

Schupack D et al. Neurogastroenterol Motil 2017 Triggs JR et al. Clin Gastroenterol Hepatol 2019

Jacobs CC et al. Clin Gastroenterol Hepatol 2021

CCv4.0: EGJOO

- Assumption: negative careful endoscopy
- A manometric diagnosis of EGJOO is *always* considered clinically inconclusive (key update from prior versions and known *natural history*)
- Clinically relevant conclusive diagnosis of EGJOO
 - Elevated median IRP in the primary **and** secondary position **and** ≥20% swallows with elevated intrabolus pressure (IBP) in the supine position
 - Evidence of some peristalsis (not an achalasia pattern)
 - Clinically relevant symptoms: dysphagia and/or non-cardiac chest pain
 - At least one other investigation supporting obstruction: timed barium esophagram (TBE) or functional lumen imaging probe (FLIP)
- Additional considerations to support manometric evidence of EGJOO
 - Rapid drink challenge, solid food swallowing, pharmacologic provocation

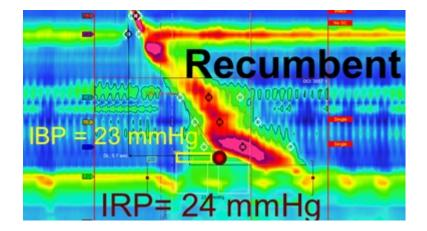



Bredenoord AJ et al. Neurogastroenterol Motil 2021 Yadlapati R et al. Neurogastroenterol Motil 2021

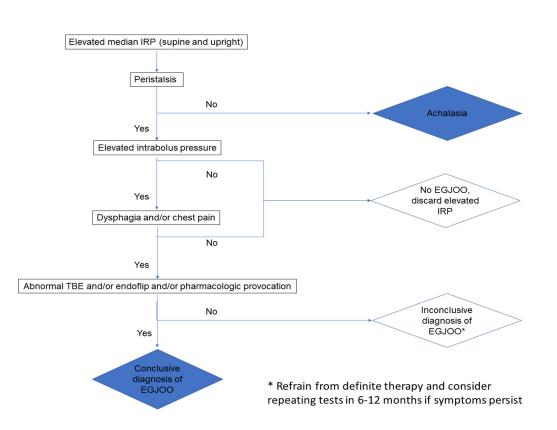



CCv4.0: Inconclusive Achalasia

- Inconclusive achalasia key possibilities
 - Absent contractility with median IRP at upper limit of normal in one or both positions
 - Some peristalsis in changing position from achalasia type I or II pattern in primary position
 - Abnormal median IRP with evidence of spasm and peristalsis: inconclusive type III achalasia
 - If patient is on opioids and has type III achalasia pattern
 - Suggested to study off opioids if possible
- Suggestion to do TBE or FLIP to determine if definitive achalasia therapy recommended

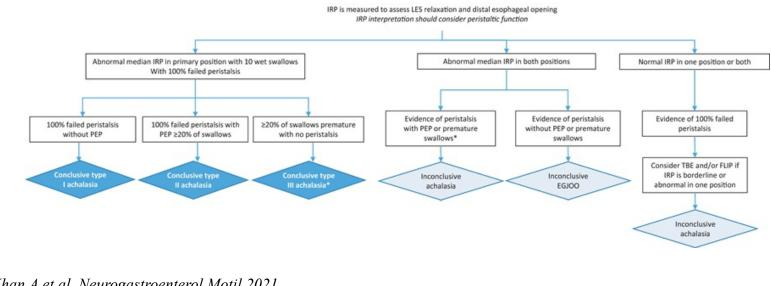

NYULangone



Khan A et al. Neurogastroenterol Motil 2021 Yadlapati R et al. Neurogastroenterol Motil 2021

Further Investigation: TBE

- TBE utility
 - Different metrics have been used
 - Addition of barium tablet can increase the diagnostic yield for achalasia and EGJOO

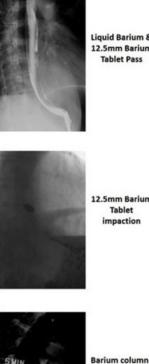

Liquid Barium & 12.5mm Barium **Tablet Pass**



At 5 min

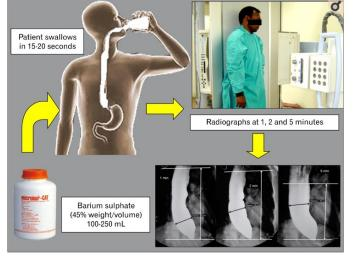



Neyaz Z et al. J Neurogastroenterol Motil 2013 Blonski W et al. Am J Gastroenterol 2018

Triggs JR et al. Clin Gastroenterol Hepatol 2019



Further Investigation: FLIP

- FLIP Panometry Assessment
 - Contractile response to distension
 - EGJ opening
 - Both can be important in attempting to support achalasia diagnosis

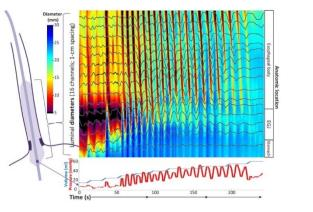

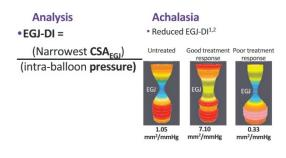

- Current evidence
 - EGJ opening metrics can support potential achalasia physiology
 - More standardized delineation recently between reduced, borderline, and normal
 - 687 patients and 35 asymptomatic controls
 - 241 patients with reduced EGJ opening
 - 86% had conclusive disorder of EGJOO or achalasia on HRM CCv4.0
 - 203 patients with normal EGJ opening
 - 99% had normal EGJ outflow per HRM CCv4.0

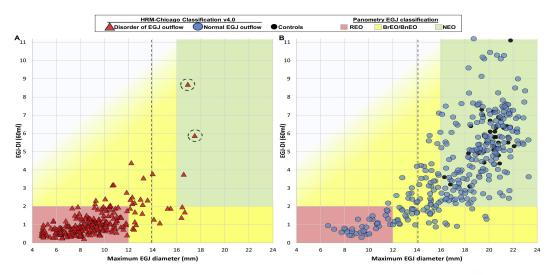



Carlson DA et al. Am J Gastroenterol 2016 Carlson DA et al. Neurogastroenterol Motil 2021 Carlson DA et al. Clin Gastroenterol Hepatol 2021 Rooney KP et al. Clin Gastroenterol Hepatol 2021



Before "Definitive" Treatments

- Inconclusive achalasia physiology assessment remains
- Potential treatments
 - Medications very limited evidence
 - Botulinum toxin injection
 - Known short-term effectiveness in carefully selected EGJOO patients across several studies
 - Smaller dilations (not pneumatic)
 - Up to 20 mm, possibly combined with injection
 - EsoFLIP therapeutic balloon
 - Small studies showing benefit in achalasia patients
 - Can dilate 21-29 mm, potentially (theoretically) less risk of perforation compared to pneumatic dilation
- Can reassess in 6-12 months
 - Consider definitive achalasia therapy later

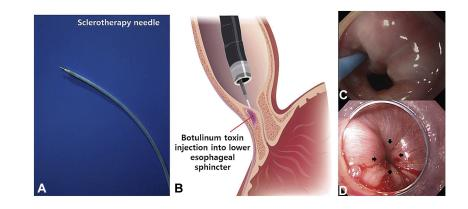



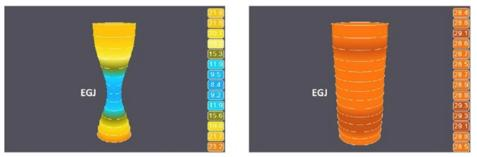





Van Hoeij FB et al. Neurogastroenterol Motil 2015 Schnurre L et al. Neurogastroenterol Motil 2020

Baumann AJ et al. Curr Opin Gastroenterol 2021

Approach to Achalasia Treatment

- Achalasia physiology confidently suspected → attempt at definitive treatment is indicated
 - If candidate considering risks of procedures
- Still do not reverse underlying pathophysiology...
- Overall aim
 - Decrease resting pressure in LES → gravity promotes esophageal emptying
 - Improved dysphagia, regurgitation, and aspiration
- Potential definitive benefit
 - Pneumatic dilation (PD) 30-40 mm
 - Laparoscopic Heller myotomy (LHM) with partial fundoplication
 - Peroral endoscopic myotomy (POEM)

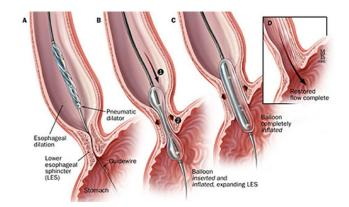

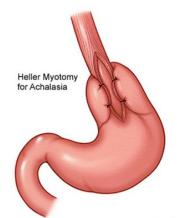







Kahrilas PJ et al. Gastroenterol 2013 Bredenoord AJ et al. Neurogastroenterol Motil 2014

European Achalasia Trial

PD versus LHM ٠

- 5-year success similar
 - Eckardt score, quality of life measures, esophageal emptying, LES ٠ pressure
- PD patients allowed two sets of dilations first two years ٠
 - 25% of PD patients had re-dilation performed after two years
- Subtyping
 - 25% type I, 65% type II, 10% type III
 - Type I similar statistical success
 - 75% LHM, 69% PD
 - Type II better with PD
 - 88% LHM, 96% PD
 - Type III better with LHM
 - 86% LHM, 48% PD
- Conclusion ٠
 - Both can be offered as first-line options for type I and II achalasia ٠





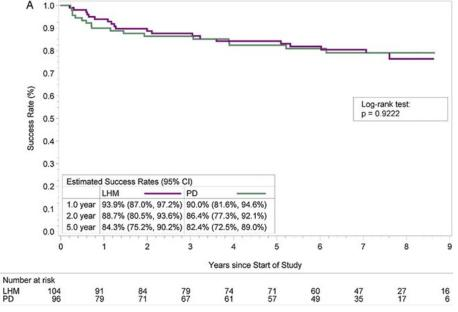

PD versus POEM

- Randomized international study of 133 achalasia patients
 - Treatment success defined by two year follow-up Eckardt score ≤3
 - Favors POEM
 - 16 of PD patients only had one 30 mm dilation (group allowed one 30 mm and one 35 mm)
 - >50% type II achalasia in both groups
 - PD group one perforation and one hospitalization, no serious adverse events in POEM group
 - POEM had more reflux esophagitis (41% versus 7%, p=0.002)

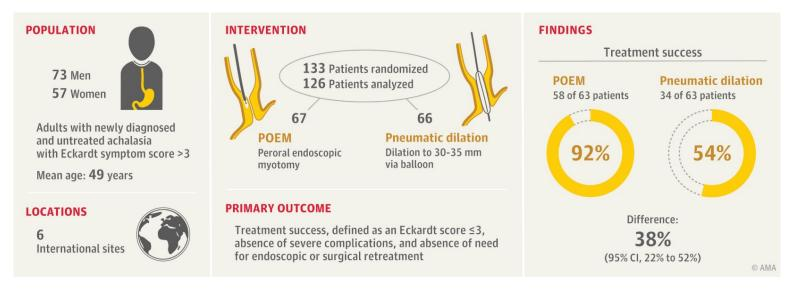



Ponds FA et al. JAMA 2019

LHM versus POEM

- NEJM randomized study of 221 achalasia patients
 - POEM versus LHM (with Dor fundoplication)
 - Primary end point Eckardt score ≤3 at two years
 - Analyzed as a noninferiority study
 - POEM noninferior at 2 years
 - Over 70% in both groups type II achalasia
 - Two year GERD follow-up
 - Reflux esophagitis higher in POEM (44% versus 29%, significant)
 - pH study positivity similar (30% versus 30%) but only 126 patients had pH studies
 - PPI use higher with POEM (53% versus 27%)

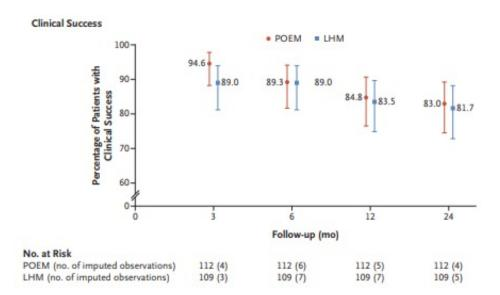





Comparing Treatments

- Meta-analysis comparing treatments by subtype
 - 1575 achalasia patients
 - POEM best for type I and type III achalasia
 - PD, LHM and POEM equivalent for type II achalasia

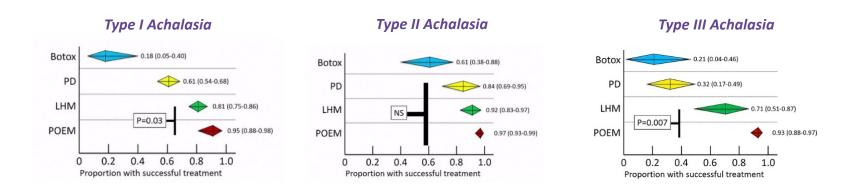





GERD Post-treatment

- PD evidence: generally low frequency
 - 15% at one year by pH study in European achalasia trial
- Meta-analysis comparing LHM (2581 patients) to POEM (1582 patients)
 - Higher rates of GERD by esophagitis, pHmetry or symptom analysis
 - Studies heterogeneous without standardization
 - Consider partial fundoplication after?

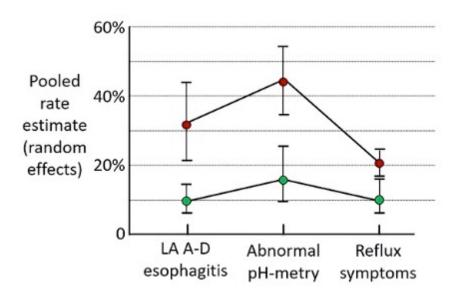





Achalasia Treatment Summary

- Two network meta-analyses
 - Surgical Endoscopy 2020
 - POEM and LHM have comparable efficacy and may increase treatment success compared to PD with low confidence in estimates
 - POEM may have lower rate of serious adverse events compared to LHM and PD, but higher risk of GERD
 - The Lancet 2021
 - POEM and LHM should be the preferred treatments for idiopathic achalasia
 - PD performed worse, and its role is less certain
- Society guidelines summary: ACG 2020 and ASGE 2020 most updated
 - LHM, PD and POEM are effective treatment options for type I and type II achalasia
 - Preference for tailored and longer myotomy for type III achalasia
 - Local expertise and shared decision-making are relevant



Vaezi MF et al. Am J Gastroenterol 2020 Khashab MA et al. Gastrointest Endosc 2020 Facciorusso A et al. Surg Endosc 2020 Mundre P et al. Lancet Gastroenterol Hepatol 2021



General Recommendations

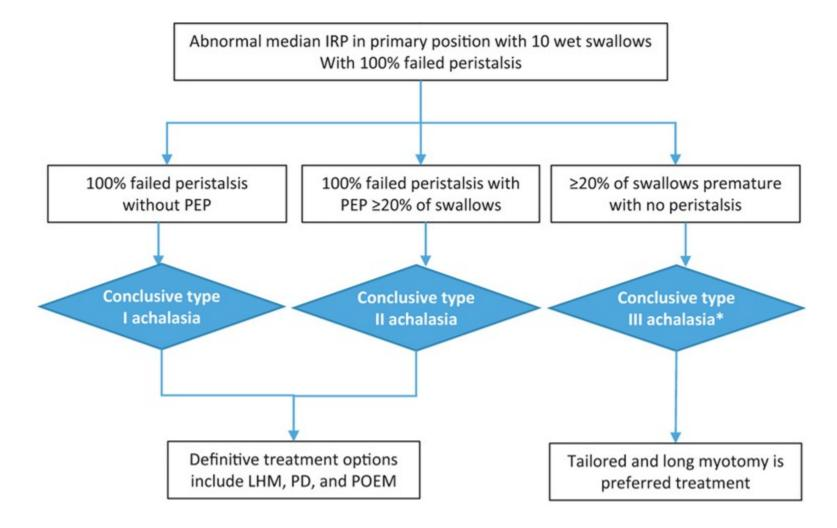



Khan A et al. Neurogastroenterol Motil 2021

NYU Langone Health

Pearls of Treatment

- Type I and type III achalasia: multi-disciplinary discussion often important
 - Progressive type I: does anatomy guide surgical benefit (e.g. esophageal straightening?)
 - Type III or potential embedded spasm in type II: where does spasticity proximally start?
 - May have to rely on FLIP and/or esophagram
- Blown-out myotomy (BOM)
 - Increasingly recognized adverse event and pseudo-diverticulum from LHM or POEM
 - Mechanism? \rightarrow wall strain in the area weakened by myotomy
 - From residual spastic contractility and/or continued EGJOO
 - Importance of ensuring complete EGJ disruption and lack of spastic contractions proximally
 - Precision myotomy based on diagnostic studies may be needed
 - Long POEM for type III achalasia; limited to EGJ for non-spastic achalasia
 - More outcome studies needed
 - Recent type II achalasia study of 91 POEMs randomized to short versus standard POEM: similar 1-year success; less GERD by pH study in short POEM group

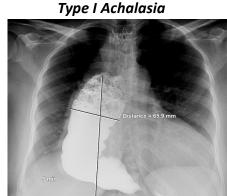

Type II Achalasia

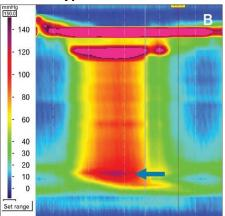



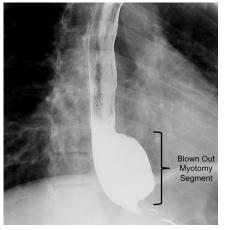

POEM Length

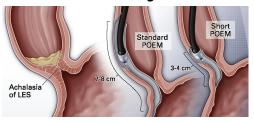



Kim HH et al. J Neurogastroenterol Motil 2013 Vaezi MF et al. Am J Gastroenterol 2020 *Triggs JR et al. Gastrointest Endosc 2021 Gu L et al. Gastrointest Endosc 2021*



Refractory Disease and Future Directions

- Failed treatment
 - Reassess carefully diagnostically → was therapy incomplete?
 - PD, LHM and POEM can all be options for retreatment after individual assessment
 - Local expertise important
 - Esophagectomy
 - Surgically fit patients with megaesophagus failing other therapies
- Future
 - Further understanding of subtypes across the achalasia spectrum with diagnostic tools
 - More tailored treatments in this spectrum
 - Designed to minimize GERD risks as well as complications and esophageal remodeling (e.g. BOM)





Conclusion

- An accurate diagnosis of achalasia and primary EGJOO is paramount before deciding upon therapy.
- Subtyping achalasia guides evidence-based treatment decisions
- Local expertise and a multi-disciplinary approach are often vital in optimally treating patients with achalasia and EGJOO

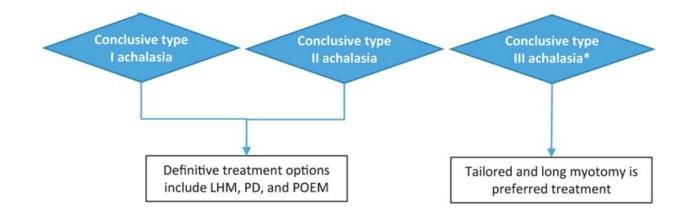





Thank You!





