

ROBOT-ASSISTED HIATAL HERNIA **REPAIR WITH** TRANSORAL INCISIONLESS FUNDOPLICATION (TIF)

> Dr. Phuong Nguyen, M.D. Dr. Daryl Pearlstein, M.D. Arrian Iraniha, B.S. Yannie Hoang, B.A.



Background



Demonstrated that combined laparoscopic HH repair and TIF (cTIF) is safe and effective at reducing reflux symptoms in a large spectrum of GERD patients.

Reference: Novel Interdisciplinary Approach to GERD: Concomitant Laparoscopic Hiatal Hernia Repair with Transoral Incisionless Fundoplication

Alyssa Y Choi, MD, Mary Kathryn Roccato, MD, Jason B Samarasena, MD, Jennifer M Kolb, MD, MS, David P Lee, MD, MPH, Robert H Lee, MD, Shaun Daly, MD, FACS, Marcelo W Hinojosa, MD, FACS, Brian R Smith, MD, Ninh T Nguyen, MD, FACS, Kenneth J Chang, MD



BENEFITS OF ROBOTIC OVER LAPAROSCOPIC HH REPAIR



Technical advantages over laparoscopic hiatal

- hernia repair with similar clinical outcomes
- Shorter length of stay (2.2 days vs 3.3 lap)
- Lower recurrence rates (13.2% vs 32.8%) lap)



Associated with improved outcomes compared to laparoscopic hiatal hernia repair

- Shorter length of stay (1.3 vs 1.8 lap)
- Lower complication rates (6.3% vs 19.2% lap)

Reference: Robotic Versus Laparoscopic Approach to Hiatal Hernia Repair: Results After 7 Years of Robotic Experience

Sean C O'Connor, Matthew Mallard, Shivani S Desai, Francisco Couto, Matthew Gottlieb, Alex Ewing, William S Cobb, Alfredo M Carbonell, Jeremy A Warren Reference: Robot-assisted hiatal hernia repair demonstrates favorable short-term outcomes compared to laparoscopic hiatal hernia repair

Basem G Soliman , Duc T Nguyen , Edward Y Chan , Ray K Chihara , Leonora M Meisenbach, Edward A Graviss, Min P Kim



WHY OUR STUDY MATTERS

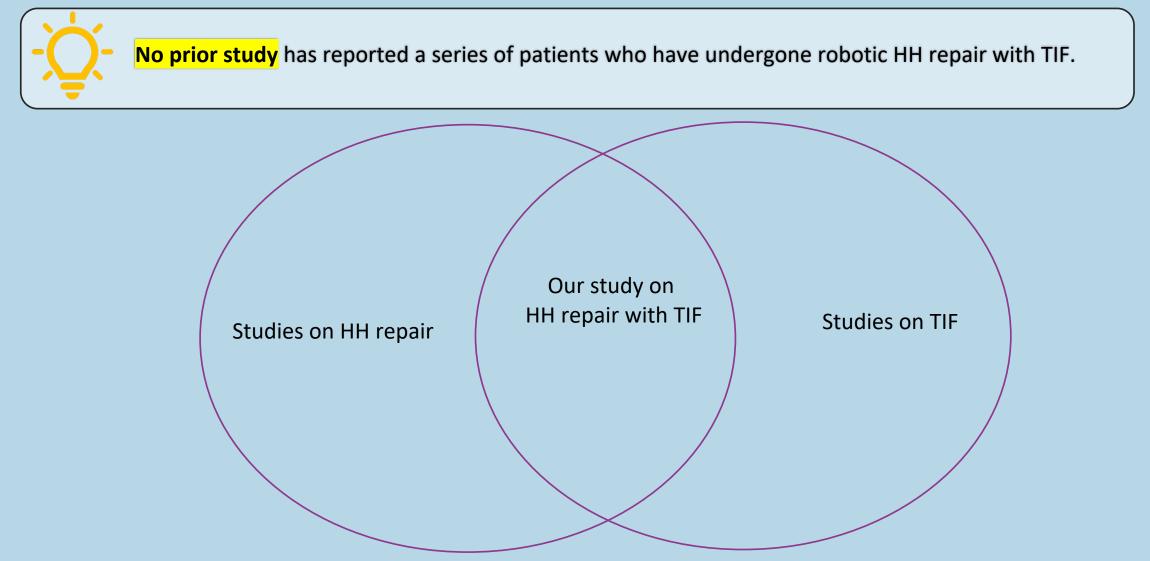

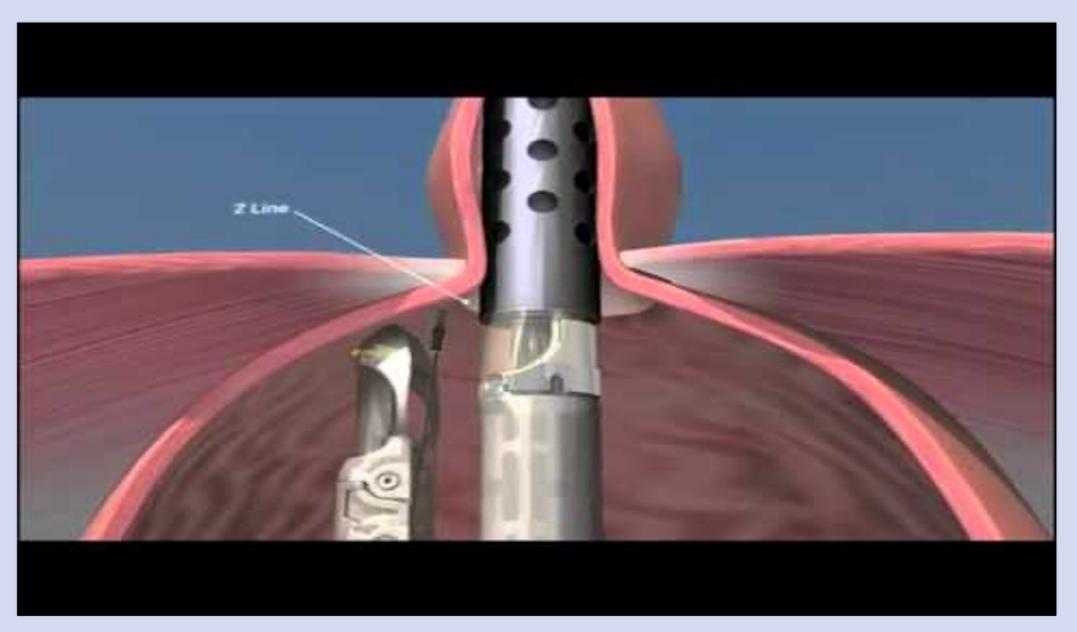







60 patients underwent cTIF.



Retrospective analysis of a series of 60 consecutive patients who underwent robot-assisted cTIF from 4/2019 to 4/2021

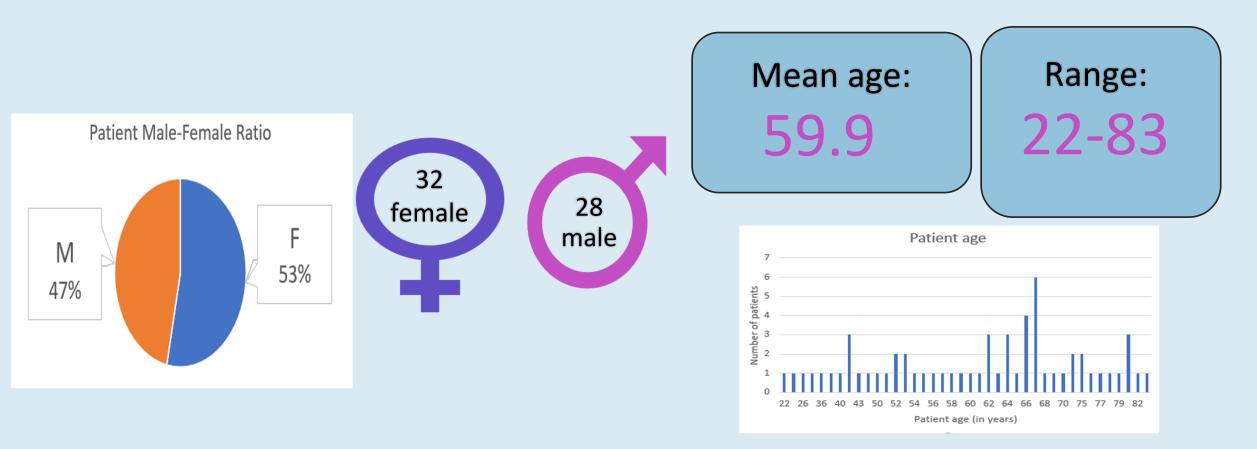



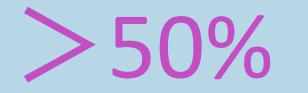

of patients had precTIF Hill Grades greater than II

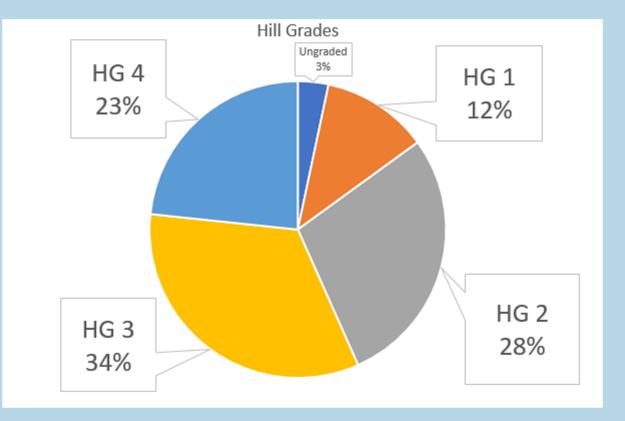

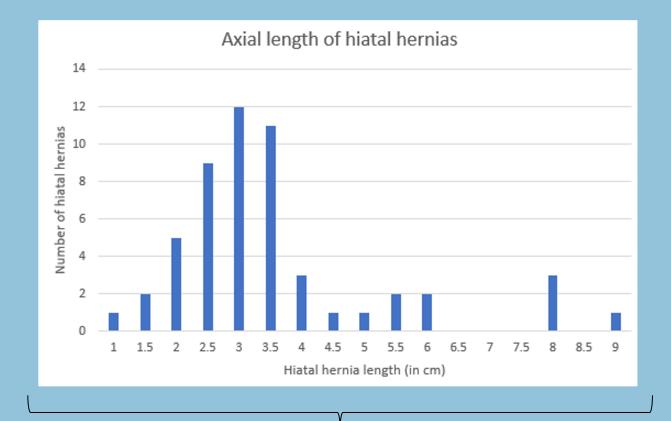

Intraoperatively, 11 patients had HHs with transverse diameters 25 cm

HH transverse diameter mean: 3.5 cm (range: 1.5-7)

HH axial length mean: <mark>3.6 cm (range 1-</mark> 9)



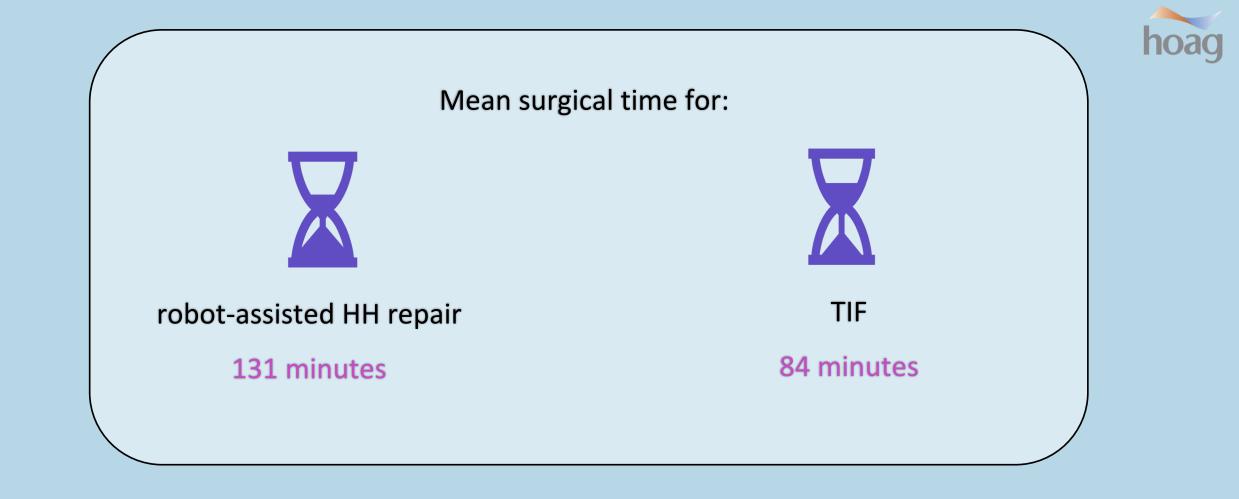

TIF Procedural success



Methods



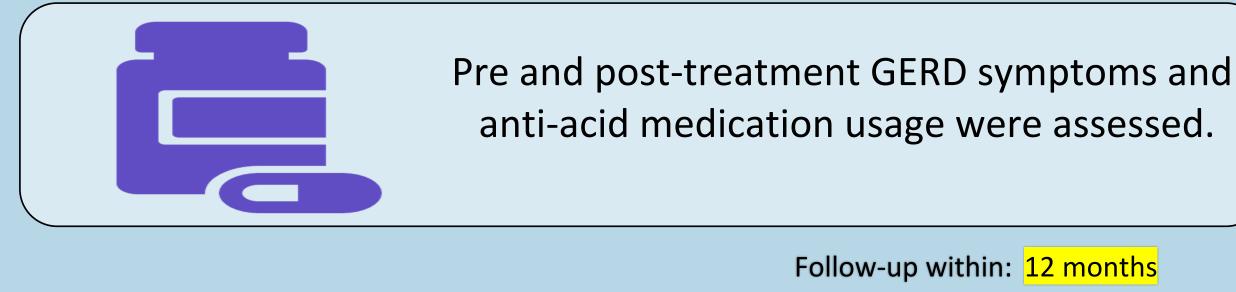

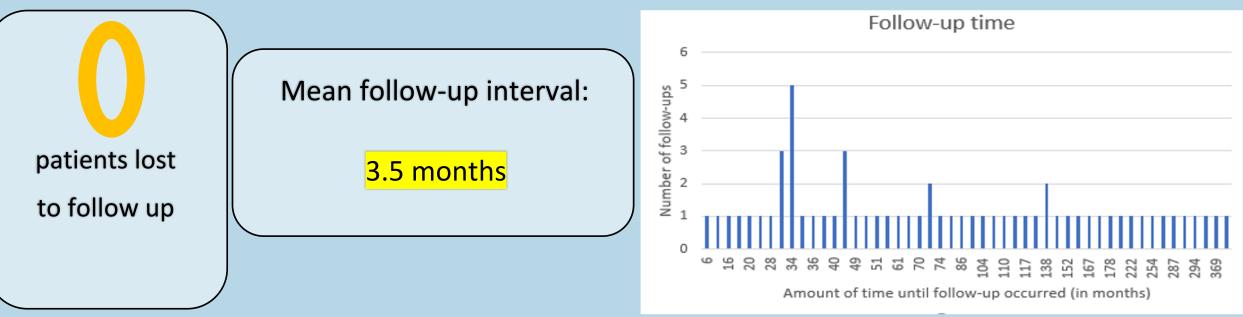

Results



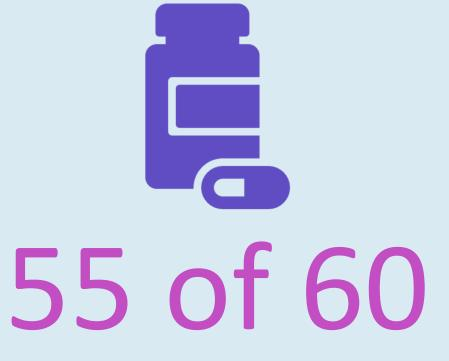

Patients on anti-acid meds before cTIF experienced symptom relief and decreased or discontinued using their meds

92%

Robot-assisted cTIF effectively reduces GERD symptoms, even in patients with larger HHs. RESULTS

Follow-up endoscopy on 18 patients revealed an intact TIF valve.

Zero patients required a preceding esophageal lengthening procedure Patients tolerated the procedure well with no reported complications.



CONCLUSION

Future studies should examine the long-term outcome of robotic-assisted cTIF vs laparoscopic cTIF.



THANK YOU!





QUESTIONS



